Anatomy And Physiology Coloring Pages

Free Printable Coloring Book | Multi-Page Collection

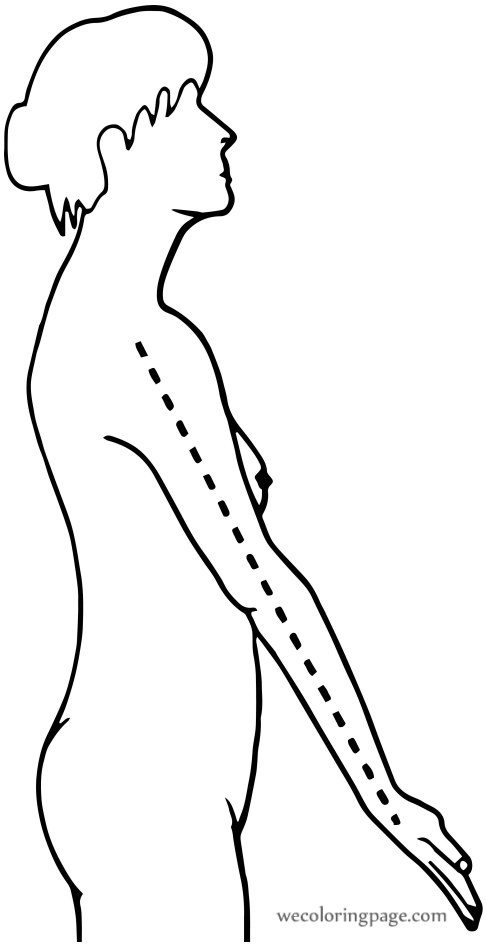


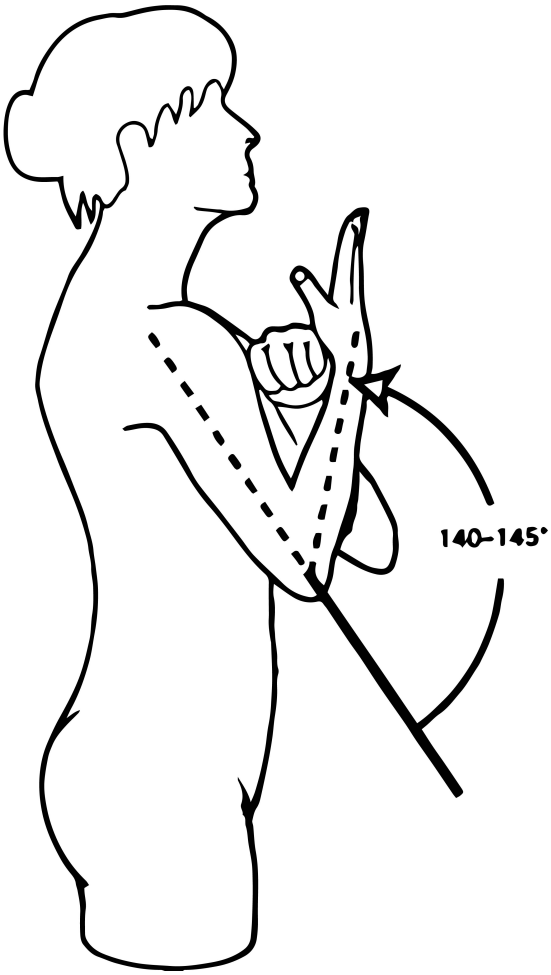
17 High-Quality Printable Pages Inside

Ready for Home, Preschool & Classroom Printing

www.wecoloringpage.com - Free Educational Art Resource




wecoloringpage.com


140–145°

Visceral Anatomy (male) 2

Copyright © The McGraw-Hill Companies, Inc. Permission required for reproduction or display

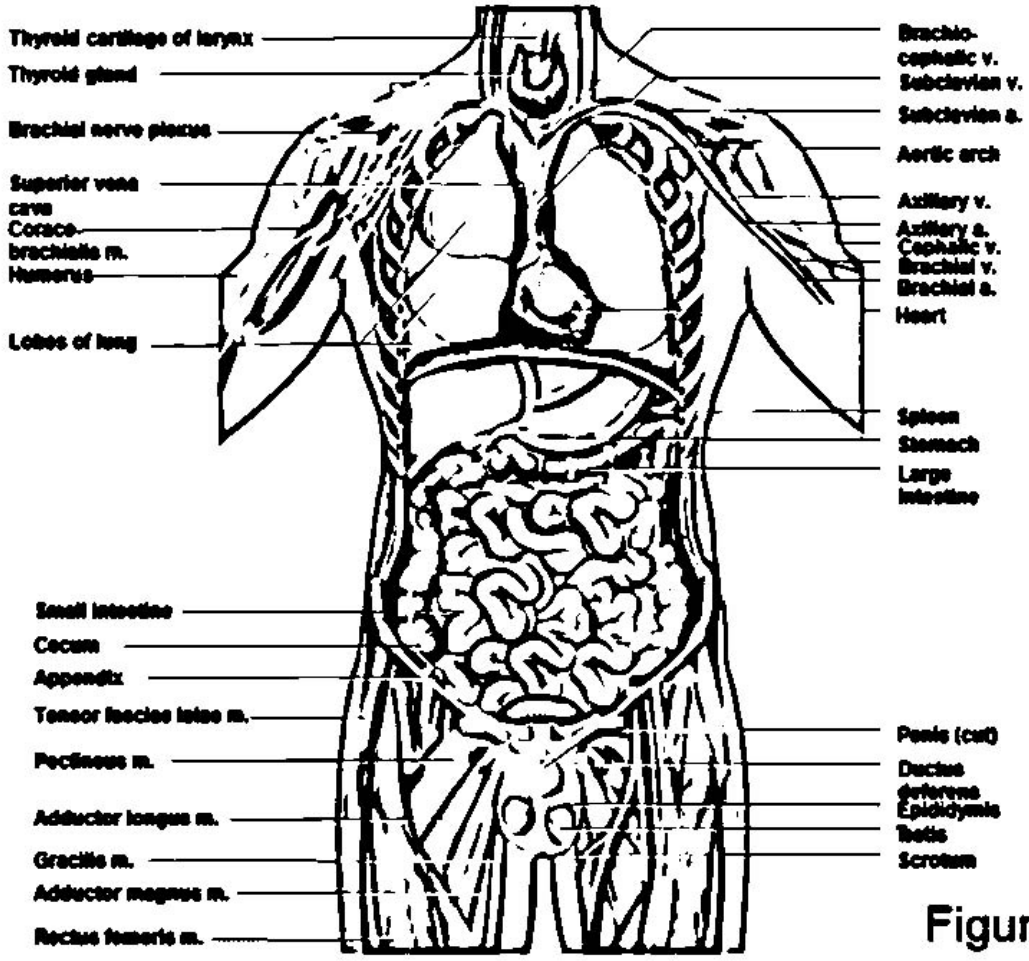
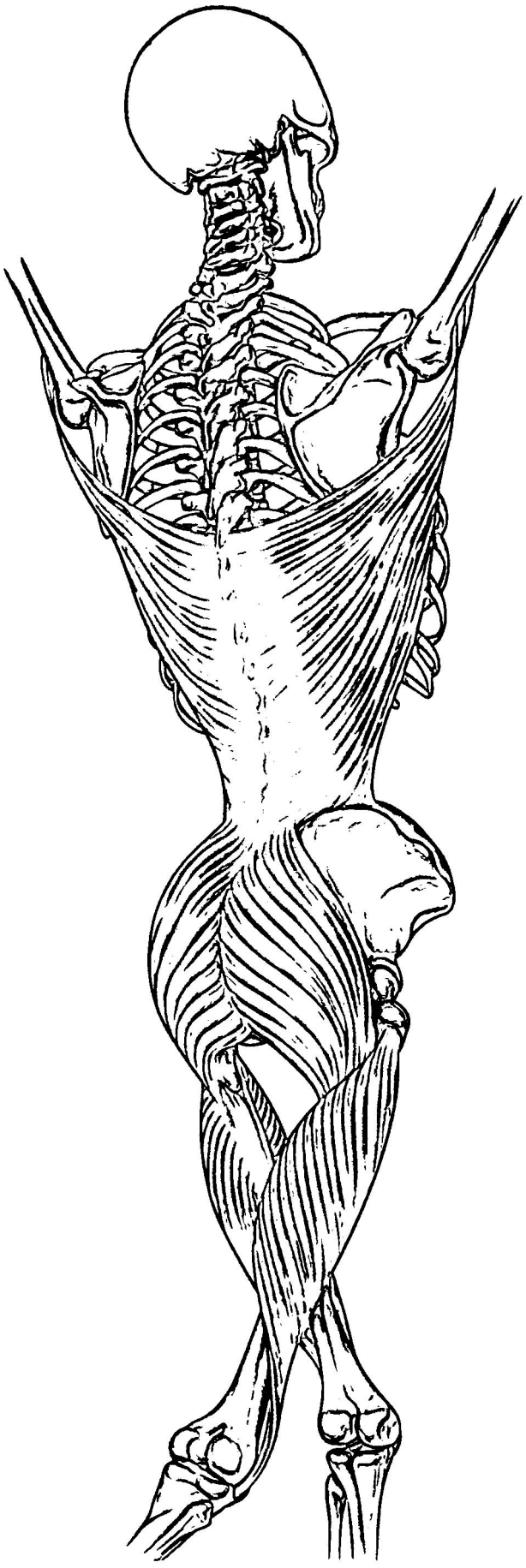
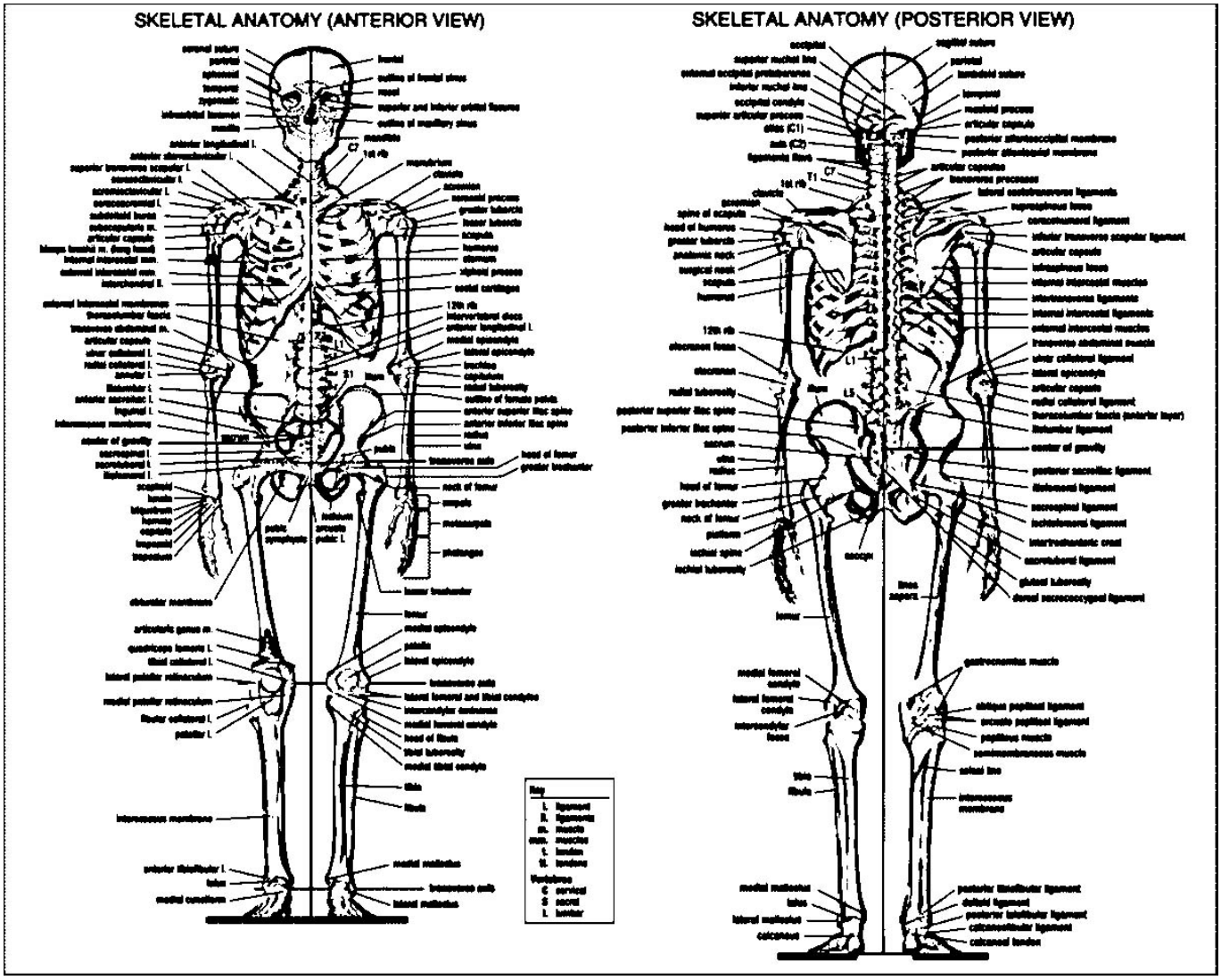
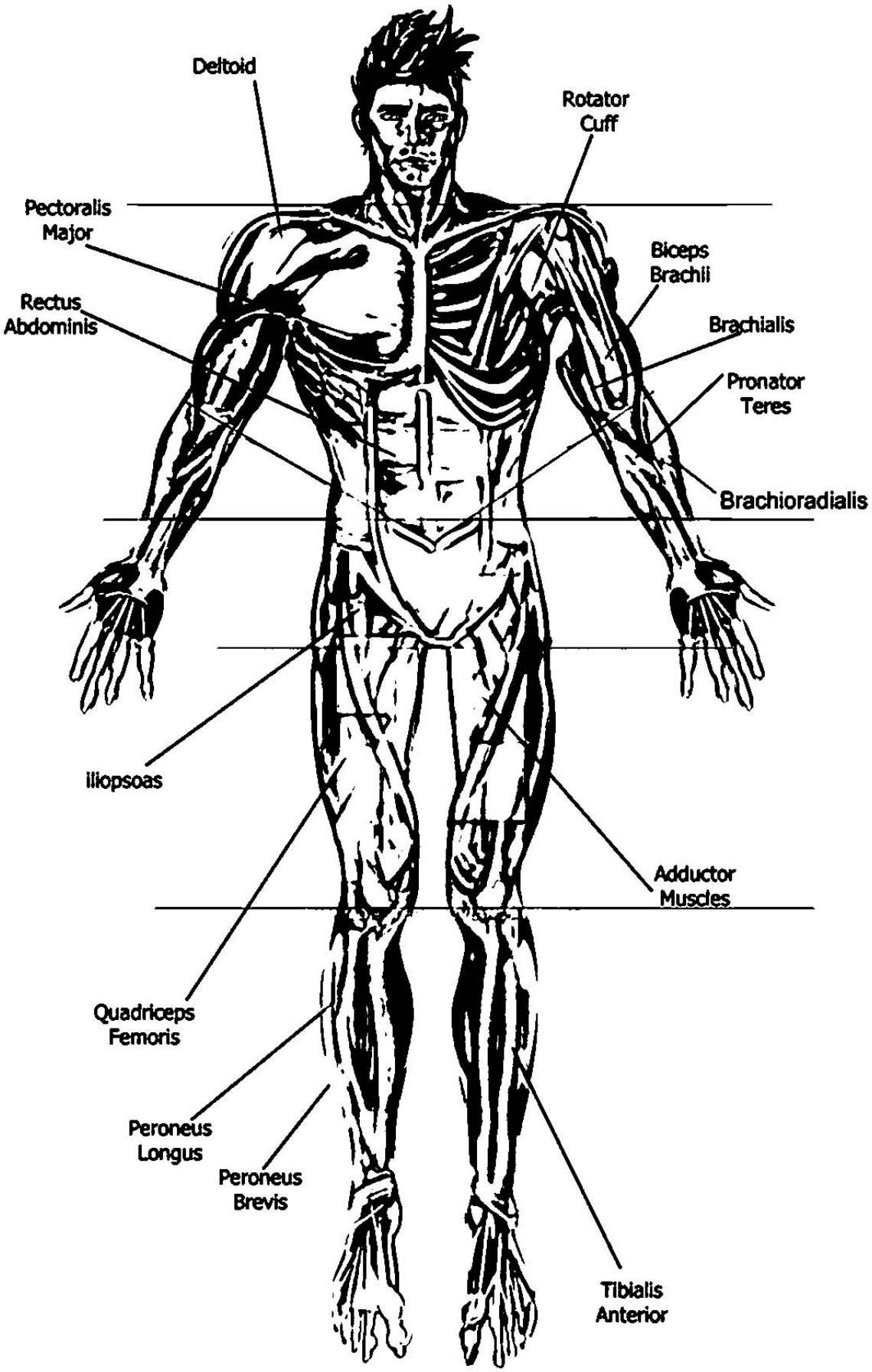
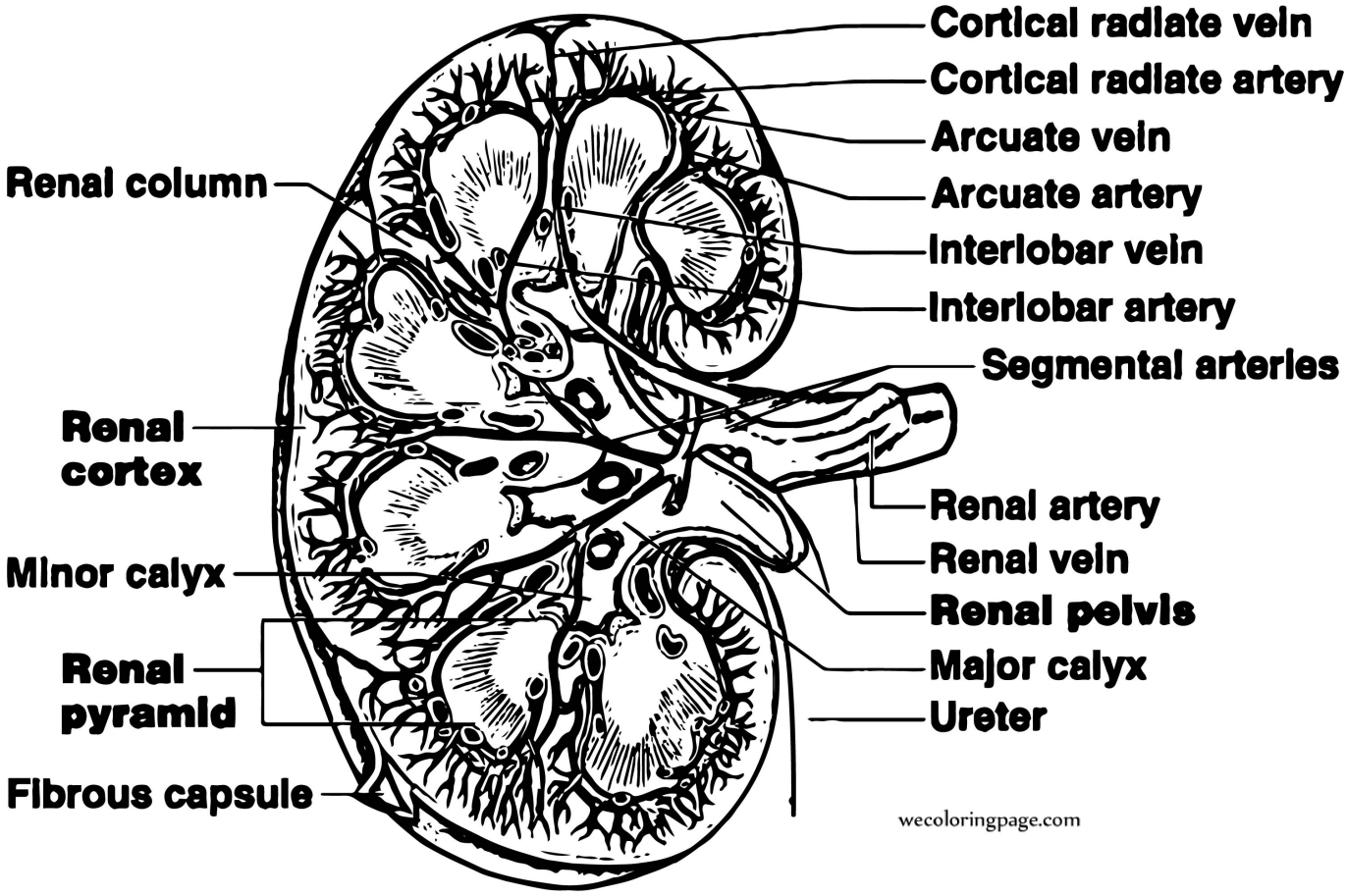


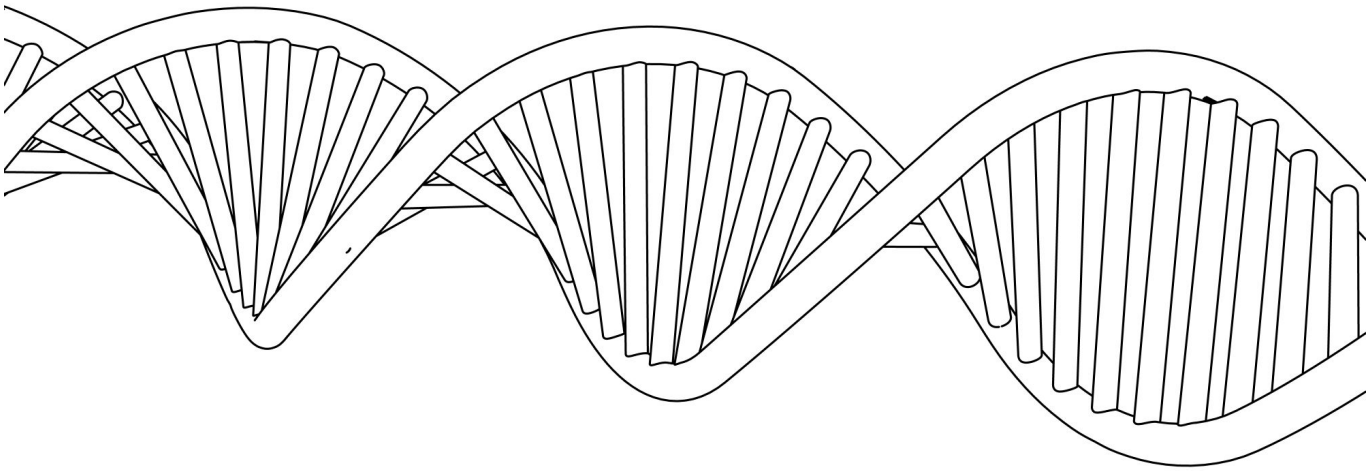
Figure A.14 A-28

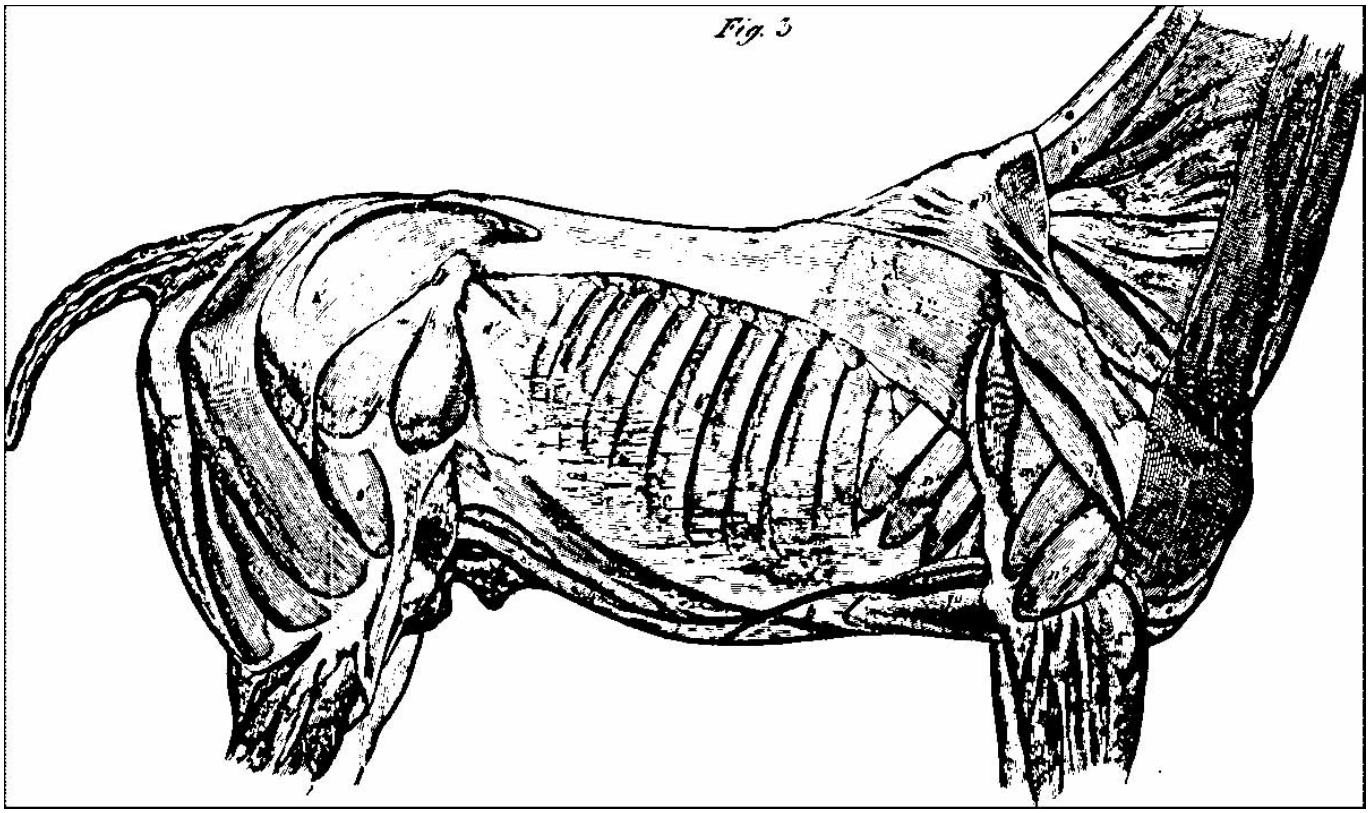


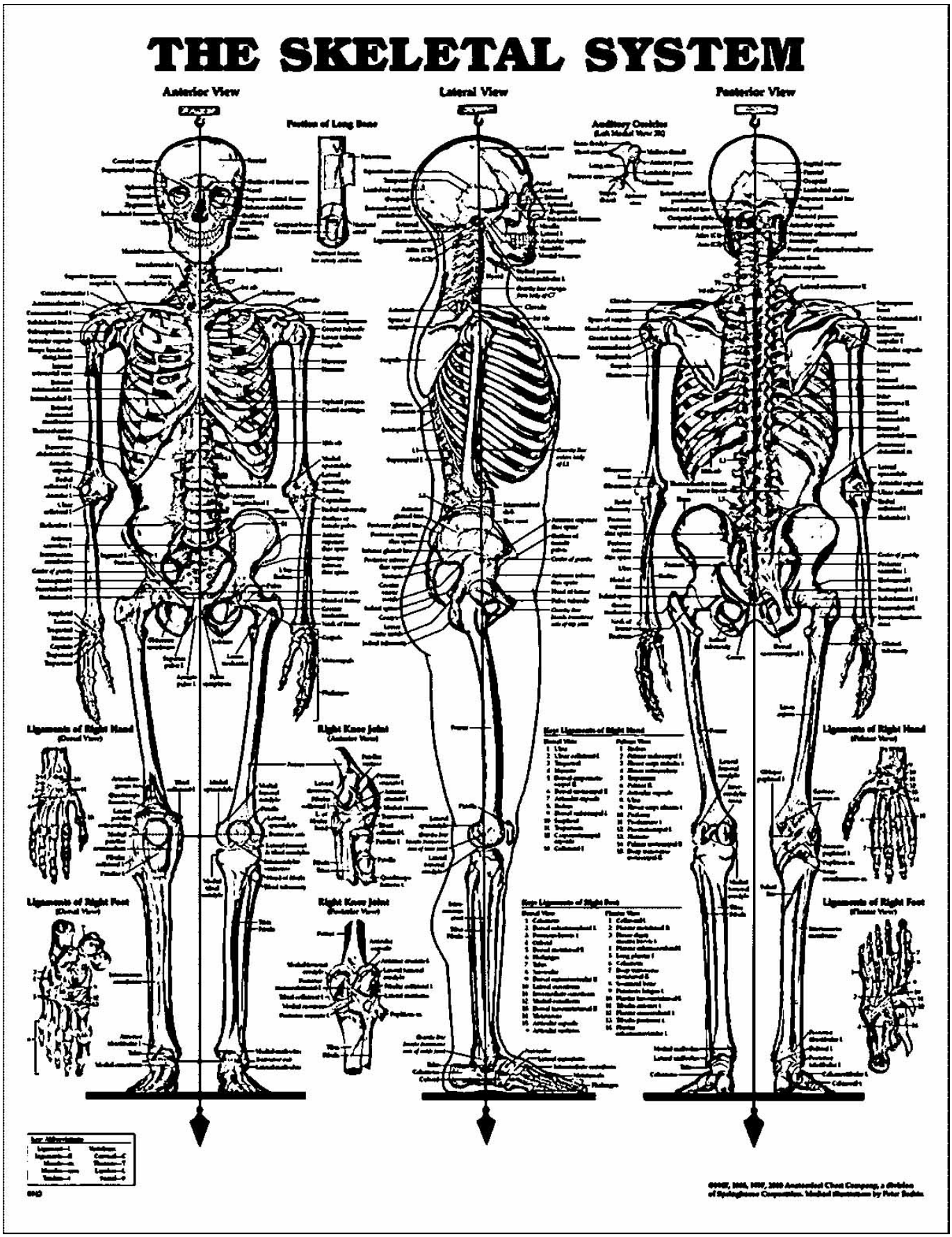

SKELETAL ANATOMY (ANTERIOR VIEW)
SKELETAL ANATOMY (POSTERIOR VIEW)

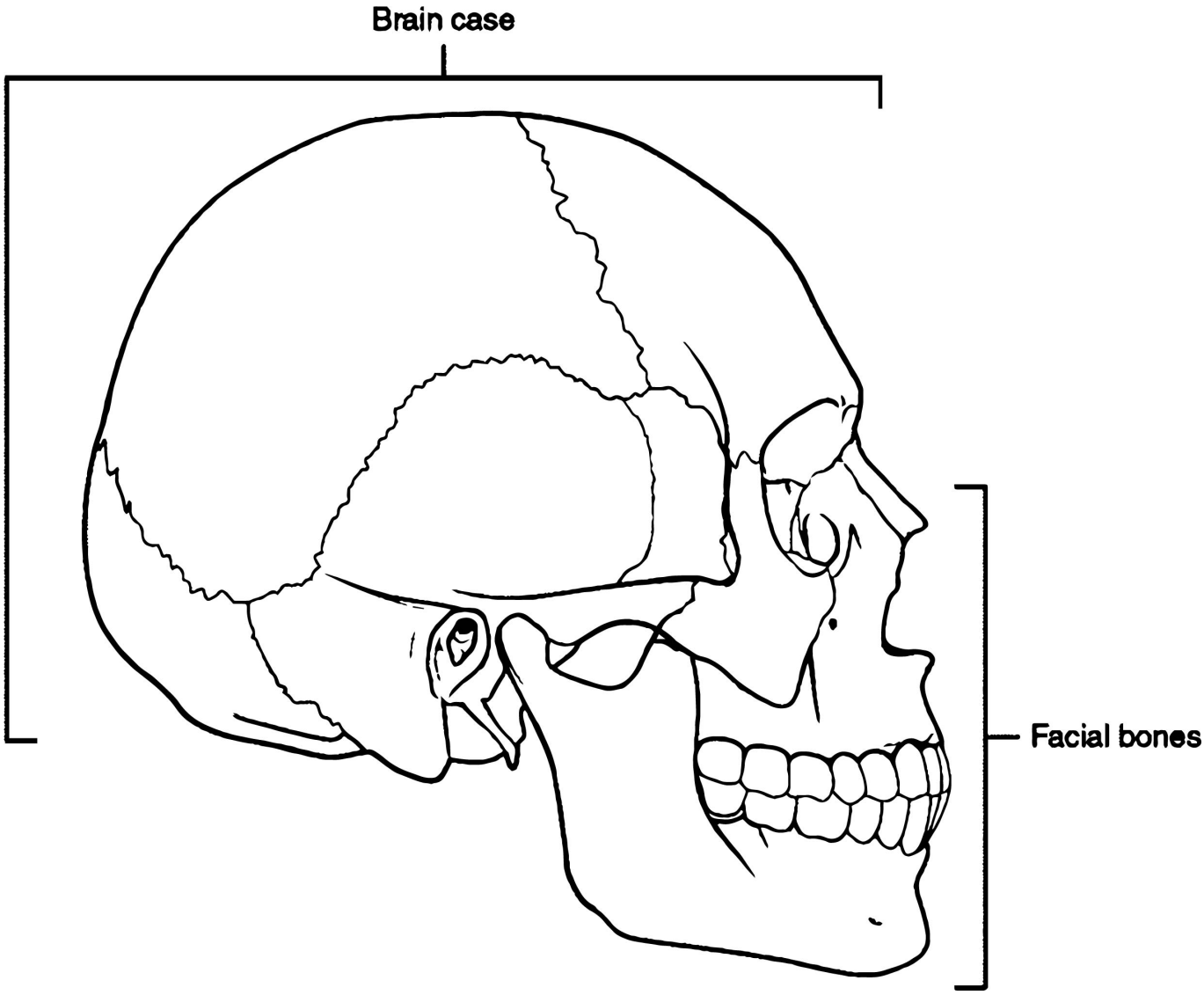

Deltoid
Rotator Cuff
Pectoralis Major
Biceps Brachii
Rectus Abdominis
Brachialis
Pronator Teres
Brachioradialis
Iliopsoas
Adductor Muscles
Quadriceps Femoris
Peroneus Longus
Peroneus Brevis
Tibialis Anterior

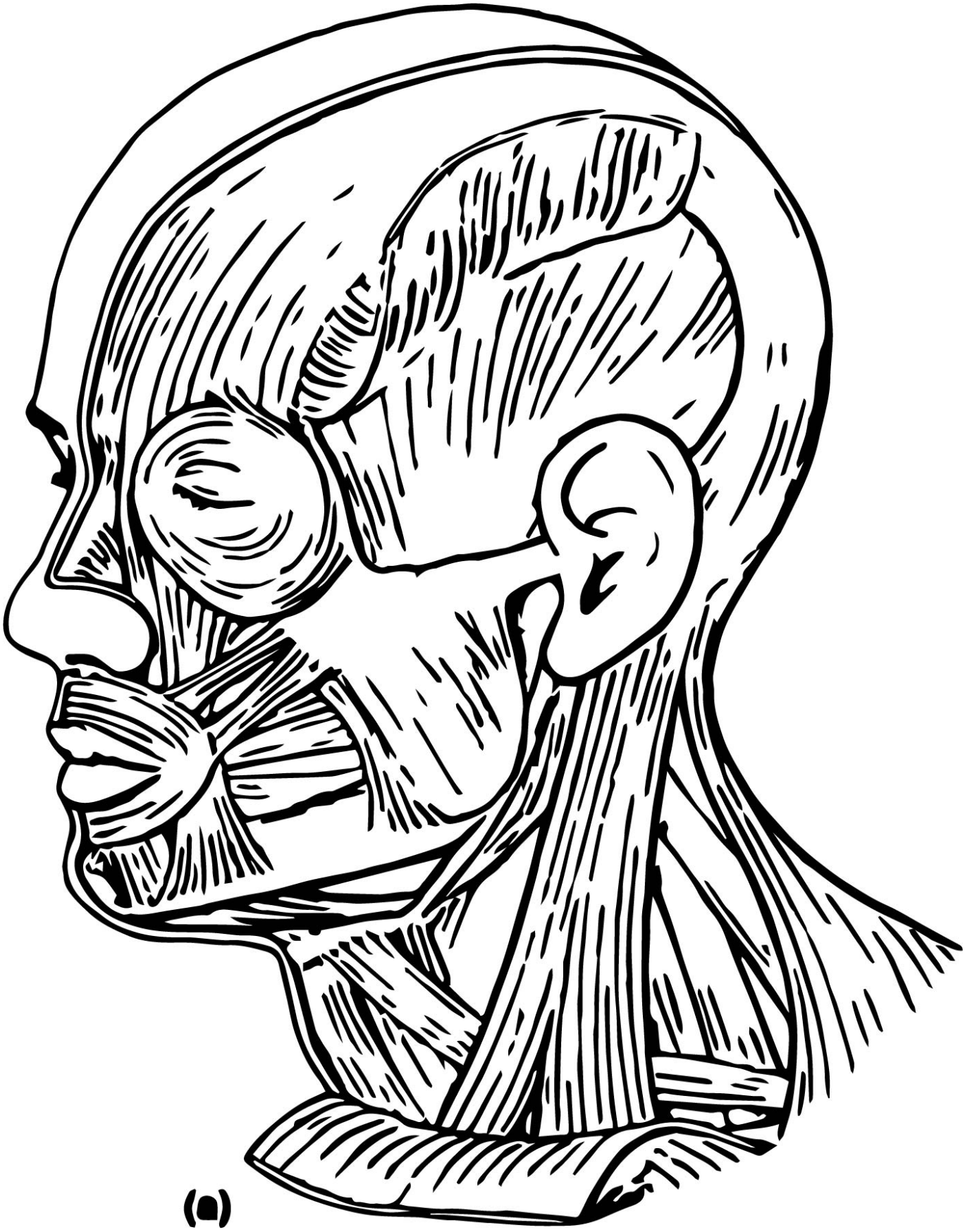

Cortical radiate vein
Cortical radiate artery
Arcuate vein
Arcuate artery
Interlobar vein
Interlobar artery
Segmental arteries
Renal artery
Renal vein
Renal pelvis
Major calyx
Ureter
Renal column
Renal cortex
Minor calyx
Renal pyramid
Fibrous capsule
wecoloringpage.com

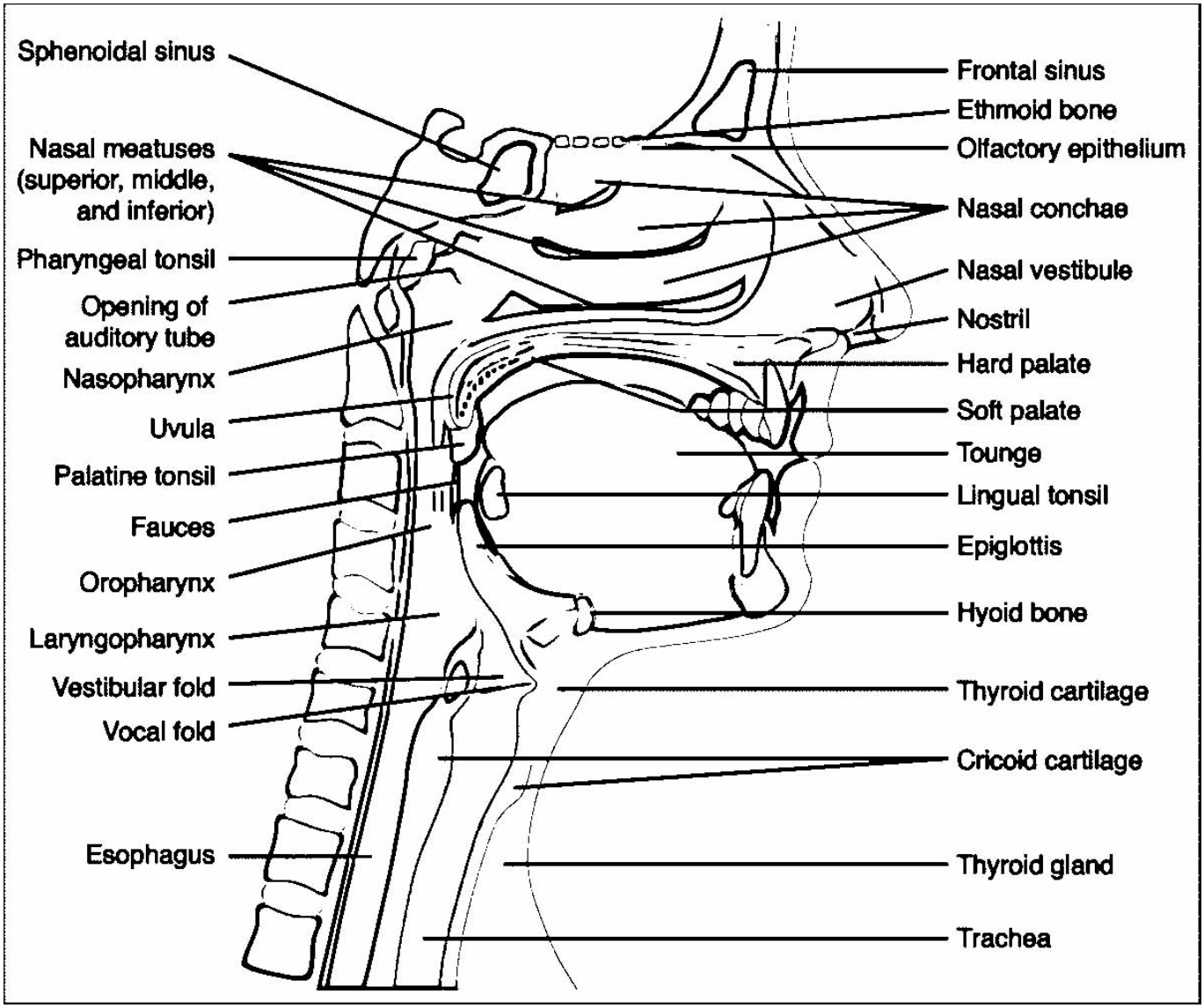


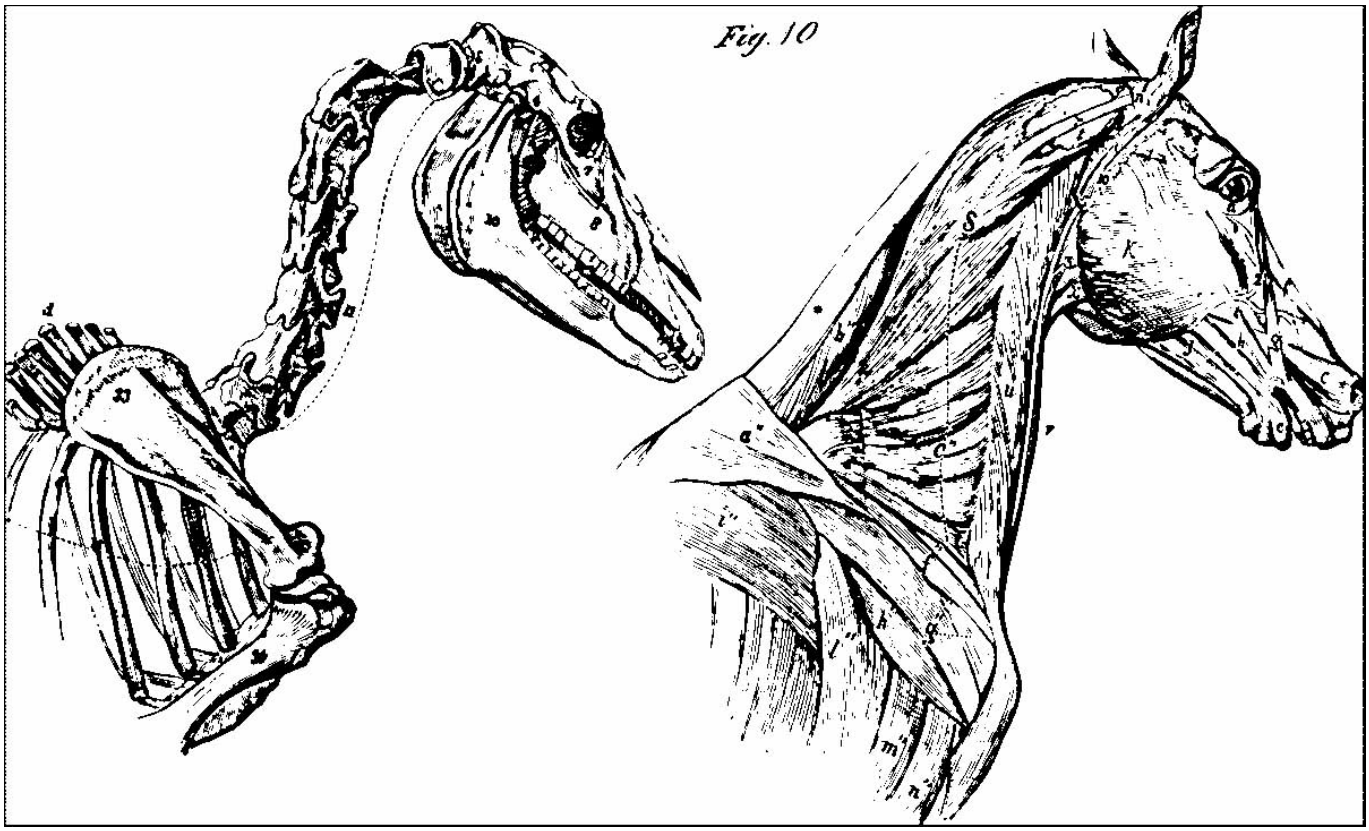

Fig. 3

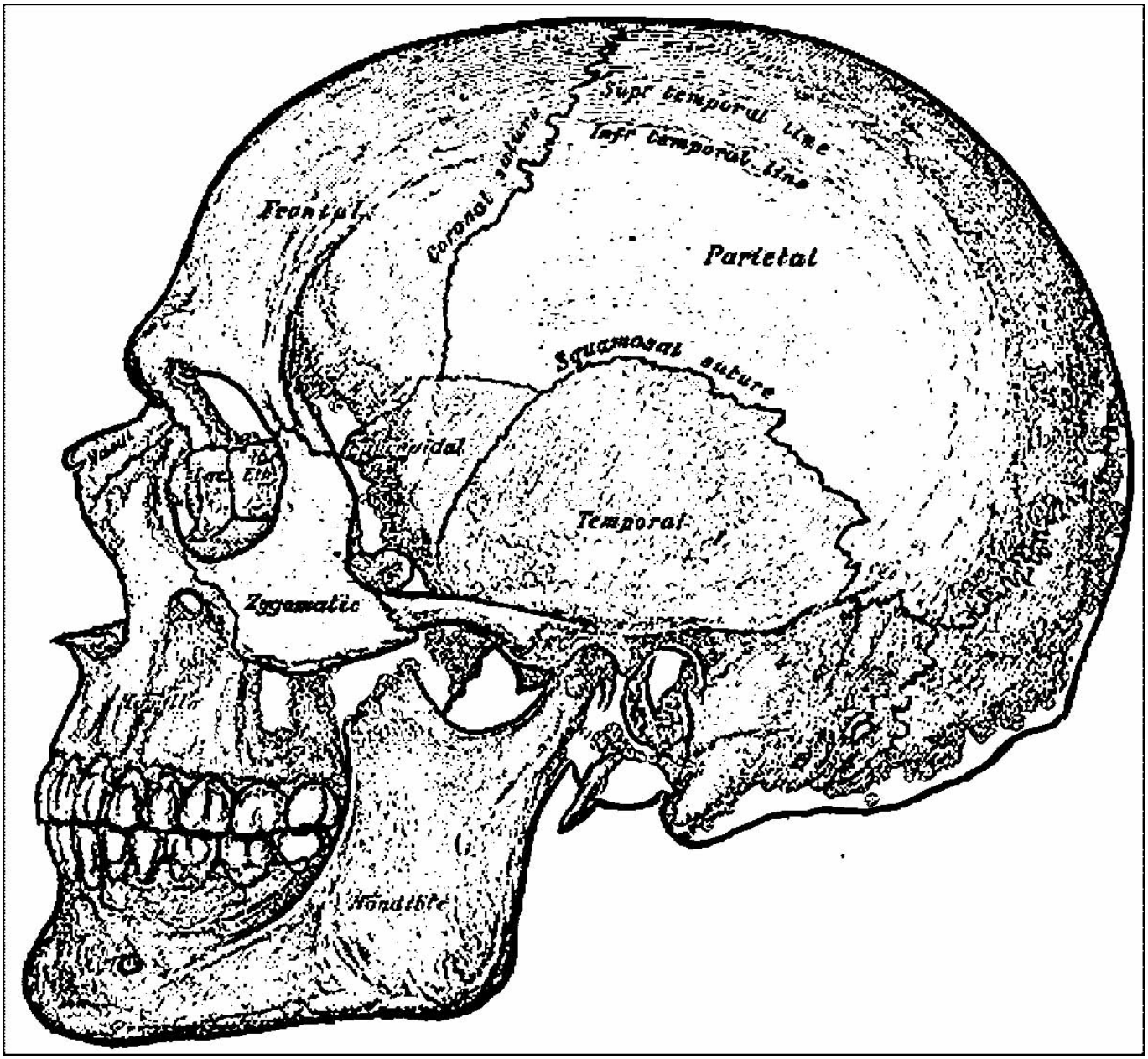

THE SKELETAL SYSTEM
Anterior View
Lateral View
Posterior View


Brain case
Facial bones




Sphenoidal sinus
Nasal meatuses (superior, middle, and inferior)
Pharyngeal tonsil
Opening of auditory tube
Nasopharynx
Uvula
Palatine tonsil
Fauces
Oropharynx
Laryngopharynx
Vestibular fold
Vocal fold
Esophagus
Frontal sinus
Ethmoid bone
Olfactory epithelium
Nasal conchae
Nasal vestibule
Nostril
Hard palate
Soft palate
Tounge
Lingual tonsil
Epiglottis
Hyoid bone
Thyroid cartilage
Cricoid cartilage
Thyroid gland
Trachea


Fig. 10


Frontal
Coronal suture
Sup temporal line
Infr temporal line
Parietal
Squamosal suture
Temporal
Zygomatic

